Table of Contents

Abdominis	

abductor	

adductor	

Anterior	
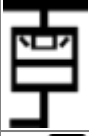

Brachialis	

brevis	

calcaneum	

Capitis	
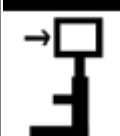

Carpi	
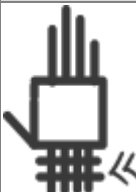

Cervicis	
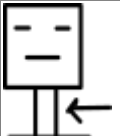

Clavicle	

Clavius	

Coccyx	
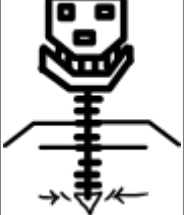

Colli	
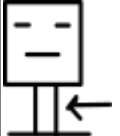

constrictor	
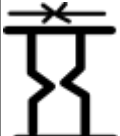

Coraco	

cuboid	

Deep	
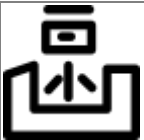

depressor	

Digiti	

dilator	

elevator	
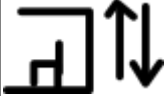

ethmoid	

extensor	
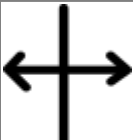

Externus	

Femur	

Fibula	
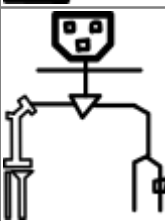

flexor	

Frontalis	

Hallucis	

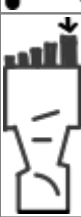

Humerus	

Hyoid	
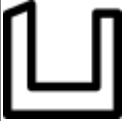

hyoid	
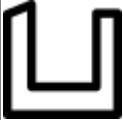

Iliac	

Iliac	
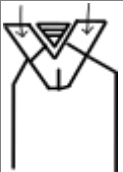

incus	

Indicis	

inferior	

Intermedius	
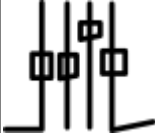

Internus	

lacrimal bone	

Lateralis	
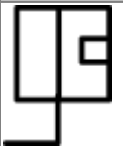

longus	

lunate	

major	

malleus	

maximus	
Medialis	
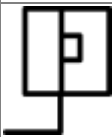

metacarpal	

Metatarsal	
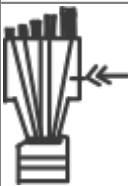

minimus	
minor	

nasal bone	

navicular	

Occipital	
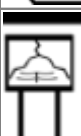

Omo	
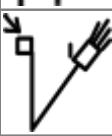

Palmaris	
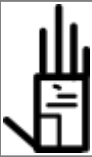

Parietalis	

Phalanges	
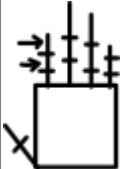

Plantaris	
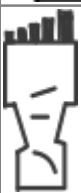

Pollicis	

Posterior	
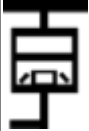

pronator	

Pubic	
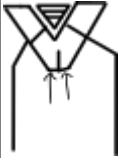

Pubo	

Radialis	

Radius	

scaphoid	
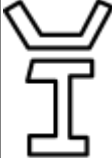

Scapularis	
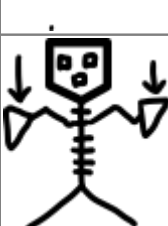

Spinae	
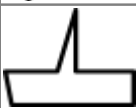

Spinalis	
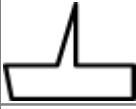

stapes	

Sterno	

Superficial	

Superior	

supinator	

talus	

Temporalis	

tensor	

Thoracis	
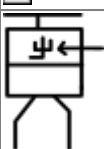

Tibia	
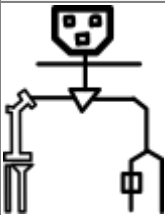

trapezium	

trapezoid	
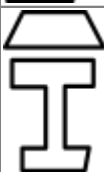

triquetral	

Ulna	

Ulnaris	

vomer	

From:

<https://mantrakshar.co.in/> - Kshtrgyn

Permanent link:

<https://mantrakshar.co.in/doku.php/trash/temporary>

Last update:

2024/08/28 14:04

